

Erratum

In the March issue of *Leprosy Review*, the figures in the paper by Kumar *et al.* (Involvement of male genitalia in leprosy, pp. 70–77) were accidentally transposed. We apologize for this error, and for any inconvenience that it may have caused.



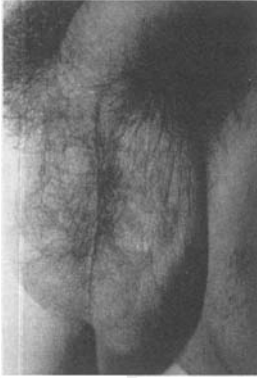

1



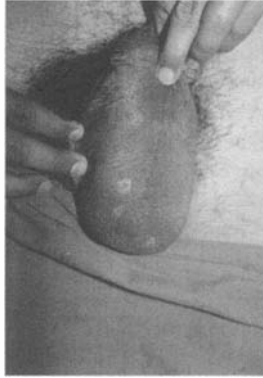

2



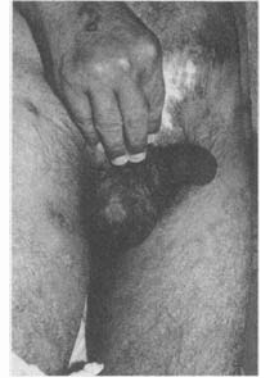

3



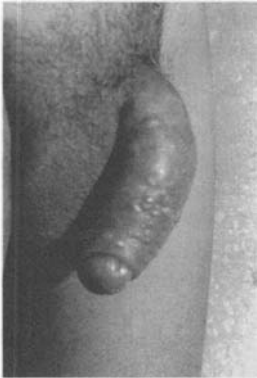

4



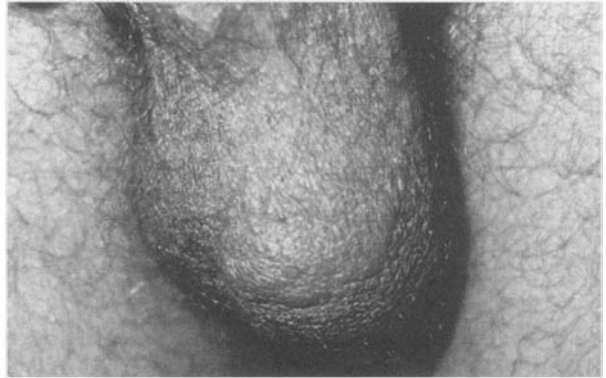

5



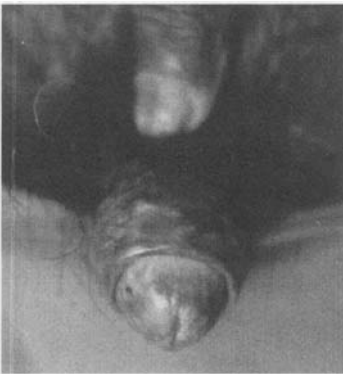

6

Figure 1. Plaque of BT leprosy in reaction on the scrotum.

Figure 2. Infiltrated papules over the scrotum in a patient with BL.

Figure 3. Lesions of BL in reversal reaction on scrotum. Scaly lesions with evidence of subsiding reaction are evident on the thighs.

Figure 4. BL leprosy with histoid lesions on the shaft.

Figure 5. Infiltrated plaque lesion on the scrotum in LL leprosy.

Figure 6. Multiple necrotic ENL lesions on glans penis in LL leprosy.